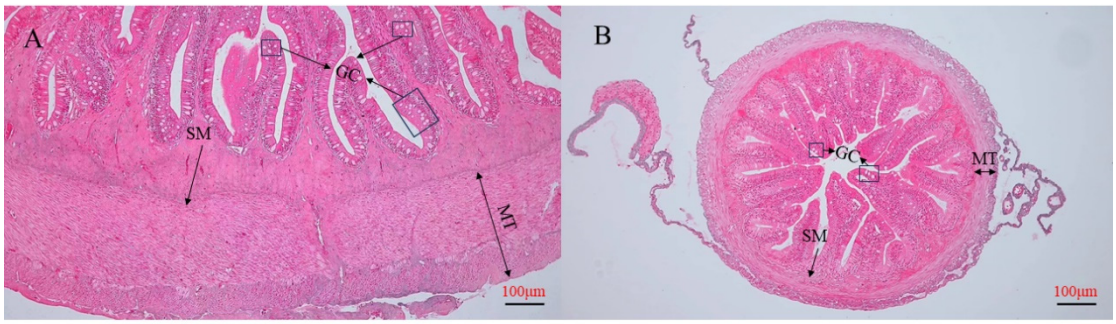


Figure S3. Photomicrograph of the mid-intestine of NGE (A) and GRE (B). MT, muscular thickness; SM, submucosa; GC, goblet cells (bright or transparent).